

#### ORIGINAL ARTICLE

# Defective NDUFA9 as a novel cause of neonatally fatal complex I disease

B J C van den Bosch,<sup>1,2</sup> M Gerards,<sup>1,2</sup> W Sluiter,<sup>3</sup> A P A Stegmann,<sup>1</sup> E L C Jongen,<sup>1</sup> D M E I Hellebrekers,<sup>1</sup> R Oegema,<sup>4</sup> E H Lambrichs,<sup>1</sup> H Prokisch,<sup>5,6</sup> K Danhauser,<sup>5,6</sup> K Schoonderwoerd,<sup>4</sup> I F M de Coo,<sup>7</sup> H J M Smeets<sup>1,2</sup>

#### ABSTRACT

► An additional table is published online only. To view this file please visit the journal online (http://jmg.bmj.com/ content/49/1.toc).

<sup>1</sup>Department of Clinical Genetics, Unit Clinical Genomics, Maastricht University Medical Centre, Maastricht, The Netherlands <sup>2</sup>School for Oncology and Developmental Biology, Maastricht University Medical Centre, Maastricht, The Netherlands <sup>3</sup>Centre for Lysosomal and Metabolic Diseases, Erasmus MC, Rotterdam, The Netherlands <sup>4</sup>Department of Clinical Genetics, Erasmus MC, Rotterdam, The Netherlands <sup>5</sup>Institute of Human Genetics, Technische Universität München, Munich, Germany <sup>6</sup>Institute of Human Genetics, Helmholtz Zentrum München, German Research Centre for Environmental Health, Neuherberg, Germany <sup>7</sup>Department of Neurology, Erasmus MC, Rotterdam, The Netherlands

#### **Correspondence** to

Dr B J C van den Bosch, Department of Genetics and Cell Biology, Maastricht University, P.O. Box 616, 6200 MD Maastricht, The Netherlands; bianca.vanden.bosch@mumc.nl

BJCB and MG contributed equally to this work.

Received 30 August 2011 Accepted 18 October 2011 Published Online First 23 November 2011 **Background** Mitochondrial disorders are associated with abnormalities of the oxidative phosphorylation (OXPHOS) system and cause significant morbidity and mortality in the population. The extensive clinical and genetic heterogeneity of these disorders due to a broad variety of mutations in several hundreds of candidate genes, encoded by either the mitochondrial DNA (mtDNA) or nuclear DNA (nDNA), impedes a straightforward genetic diagnosis. A new disease gene is presented here, identified in a single Kurdish patient born from consanguineous parents with neonatally fatal Leigh syndrome and complex I deficiency.

**Methods and results** Using homozygosity mapping and subsequent positional candidate gene analysis, a total region of 255.8 Mb containing 136 possible mitochondrial genes was identified. A pathogenic mutation was found in the complex I subunit encoding the *NDUFA9* gene, changing a highly conserved arginine at position 321 to proline. This is the first disease-causing mutation ever reported for NDUFA9. Complex I activity was restored in fibroblasts of the patient by lentiviral transduction with wild type but not mutant NDUFA9, confirming that the mutation causes the complex I deficiency and related disease.

**Conclusions** The data show that homozygosity mapping and candidate gene analysis remain an efficient way to detect mutations even in small consanguineous pedigrees with OXPHOS deficiency, especially when the enzyme deficiency in fibroblasts allows appropriate candidate gene selection and functional complementation.

#### INTRODUCTION

Mitochondrial disorders are clinical phenotypes associated with abnormalities of the oxidative phosphorylation (OXPHOS) system. OXPHOS disorders are among the most common inherited metabolic disorders, with a prevalence of 1 in 5000–8000, and cause significant morbidity and mortality in the population.<sup>1</sup> They can present at any age and in any tissue. A broad range of clinical features has been associated with defects in the mitochondrial DNA (mtDNA) and in nuclear genes encoding essential proteins involved in the OXPHOS system.<sup>2</sup> <sup>3</sup> Because of this dual genetic control, segregation of OXPHOS disorders can be complex with maternal, autosomal recessive, autosomal dominant or X linked inheritance patterns. Mutations in nuclear mitochondrial genes include genes encoding assembly factors, complex subunits of the OXPHOS system, and genes involved in mitochondrial maintenance or metabolism in general.<sup>4</sup> Mutations in different genes can lead to similar phenotypes, while mutations in the same gene can give rise to different phenotypes, illustrating the clinical and genetic heterogeneity of these diseases. Nuclear genes are likely the major cause of mitochondrial disease, especially in affected children, and, based on the mitochondrial proteome, potentially more than 1500 genes could be involved.<sup>5</sup> Pathogenic mutations have been identified in  $\sim 100$  genes during the past years. However, mutations are often limited to only one or a few patients and families. The genetic cause still remains unknown in a large proportion of patients with mitochondrial disease.<sup>6</sup>

Several approaches exist to identify gene defects in patients with mitochondrial disease, such as conventional sequencing of candidate genes,<sup>5–7</sup> family based approaches,<sup>6 8–10</sup> and next generation sequencing.<sup>11–13</sup> Consanguinity or suspected relatedness of the parents of OXPHOS patients makes homozygosity mapping followed by candidate gene analysis a rapid and effective approach. Here we report the first pathogenic mutation in NDUFA9 in a patient from consanguineous parents with fatal Leigh syndrome and complex I deficiency using this approach. Subsequently, the pathogenicity of the mutation was confirmed by complementation studies in complex I deficient fibroblasts of the patient. The procedure from the initial single nucleotide polymorphism (SNP) array analysis until the identification of the mutation took about 3 weeks, indicating that this type of approach is efficient in terms of success rate, time, and costs.

#### SUBJECTS AND METHODS Clinical findings

The patient was a boy born as the first and only child from consanguineous Kurdish parents (second cousins, region Kurdistan in Iraq) at 41 weeks of gestation with a birth weight of 3.040 kg (-1 SD) and an occipitofrontal circumference (OFC) of 33.8 cm (-1 SD). No dysmorphic features were noted. A mildly depressed child was seen at birth with intact functioning of the cranial nerves and a normal somatic motor and sensory system with symmetric reflexes. After birth, the child deteriorated and suffered from a combined respiratory and

**Figure 1** Brain MRI leading to the diagnosis of Leigh syndrome. (A) Axial T2 weighted image shows high signal intensity in the basal ganglia and thalami bilaterally (open arrows). In the right thalamus, signs of striatal necrosis can be seen (closed arrow). The cerebral white matter is hyperintense. (B) Sagittal T2 weighted image, showing diffuse cerebral and cerebellar atrophy.

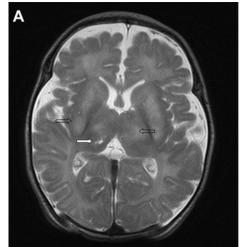

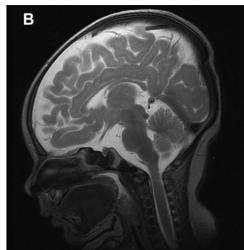

metabolic acidosis with increased lactate values up to 10 mM 12 h postpartum (hyperlactataemia >2.5 mM). A metabolic investigation in blood and urine revealed normal amino acid values, a slightly decreased total carnitine value with a slightly elevated alanine value and an increased lactate/pyruvate ratio (>20). In urine, lactic aciduria was present. Morphological investigations in muscle, including electron microscopy, did not reveal any abnormalities. Mitochondrial oxygen consumption was decreased and an isolated complex I deficiency was present in muscle (biopsy taken from right quadriceps muscle) and fibroblasts (respectively, 29% and 11% activity compared to control values). The boy developed profound hearing loss, apnoeas associated with brainstem abnormalities, and retinitis pigmentosa. A brain MRI at day 6 showed diffuse loss of supratentorial white matter and brain stem volume with T2 hyperintensities of the basal nuclei (thalamus and putamen) and a right-sided focal thalamic lesion compatible with striatal ischaemia and focal necrosis, leading to a diagnosis of Leigh syndrome (figure 1). Electroencephalograms (EEGs) taken at 1 day, 1 week, 2 and 3 weeks of age showed increased aberrations of the normal pattern with multifocal sharp waves and a discontinuous pattern. No overt epileptic seizures were seen. His legs became increasingly hypertonic with choreadystonic movements from all limbs. At 3 weeks he needed ventilatory support. He died 1 month after birth due to respiratory insufficiency. Deletions and mutations in the mtDNA were excluded as a cause of disease by, respectively, long range PCR and the Affymetrix Resequencing Mitochip 2.0 in DNA isolated from muscle as described previously.<sup>14</sup>

#### Homozygosity mapping

Homozygosity mapping was performed with the Affymetrix GeneChip Human Mapping 250 K NspI SNP array using peripheral blood DNA of the patient. The DNA was processed and labelled according to the instructions of the manufacturer. Genotypes were generated by the Affymetrix GeneChip Genotyping Analysis Software (GTYPE). For the identification of homozygous regions the online tool 'HomozygosityMapper' was used.<sup>15</sup> Candidate regions were selected in which at least 400 consecutive SNPs were homozygous in the patient.

#### **Sequence** analysis

Exons and flanking intronic regions of 40nt from the *NDUFA9* gene were PCR amplified using intronic primers (Biolegio, online supplementary table 1). The other candidate gene associated with complex I, *NDUFB2*, was not sequenced after the pathogenic NDUAF9 mutation was identified. PCR products were directly sequenced with the PRISM Ready Reaction Sequencing Kit (Perkin-Elmer Life Sciences, Boston, MA, USA) on an ABI3730 automatic sequencer (Applied Biosystems, Foster City, CA, USA).

## Blue native (BN)-polyacrylamide gel electrophoresis and western blotting

Mitoplasts from patient and control fibroblasts were isolated as previously described.<sup>16</sup> Mitochondrial protein  $(15 \ \mu g)$  were analysed on polyacrylamide gradient gels (4–16%; Invitrogen, Carlsbad, CA, USA) for the Blue native. For western blot analysis 20  $\mu g$  of total protein was used, and to visualise the specific proteins, monoclonal antibodies were used raised against

C. lupus fam.XP_534915.2301 VARLFE-MSPFEPWTTRDKVERLHITDMILPHLPGLEDLGI-QASPLEB. taurusNP_991386.1301 IGRLFE-ISPFEPWTTRDKVER HHTDKILPHLPGLEDLGV-EATPLEM. musculusNP_079634.1301 IGKLFG-LSPFEPWTTRDKVER HHISDVMPTDLPGLEDLGV-QPTPLEG. gallusNP_001006281.1302 IARFFE-ISPFEPWLTRDKVIR FHTDMILPDLPGLEDLGI-QPTPLED. rerioXP_001923772.1304 VARFFE-MNPFEPWTTRDKVIR LHTSDLKYPDLPGLEDLGI-TPASIED. melanogasterNP_649234.1326 KAKLNSFICPGTPIGGLHPARIER EAVTDKVLTGVPTLEDLGV-TLTTMEA. gambiaeXP_318516.3304 KVLLTELVSPSFPIGDVHTERVER EYVSDEVEKGVPTLEDLGV-NLTYMEC. elegansNP_497675.1330 YGKVFKCKVPLNREWME FVEVQSDILTGERTLADLGVRRLTEFEM. griseaXP_360982.1292 AALLNRVLWWDIMSADEIER EFIDQEIDRTAKTFKDLGM-EPGDISN. crassaXP_331149.1295 AGVLNKALWWPIMSADEIER EFHDOVIDPEAKTFKDLGI-EPADIA	346 346 347 349 374 352 373 336
N. crassa XP_331149.1 295 AGVLNKALWWPIMSADEIEREFHDQVIDPEAKTFKDLGI-EPADIA	339

R321

**Figure 2** Amino acid alignment of the human NDUFA9 reference sequence versus various species for position 301 to 346. Indicated is the position of the novel p.R321P mutation. The arginine at position 321 is conserved in all species shown, except for *Caenorhabditis elegans*.

Table 1	Restoration of complex I activity after
compleme	entation in fibroblasts with the p.R321P mutation
in NDUFA	9

	Cl/mg protein (% of control panel)	CI/CS (% of control panel)
Control	145	104
Control + NDUFA9 wt	89	65
Control + NDUFA9 mut	106	79
Patient	3	2
Patient + NDUFA9 wt	129	93
Patient + NDUFA9 mut	8	7

complex I subunits NDUFA9, GRIM19, NDUFB8 and 70 kDa complex II subunit (Mitosciences, Eugene, OR, USA).

#### Immunofluorescence staining

Fibroblasts were fixated with 4% paraformaldehyde followed by permeabilisation with 0.25% Triton X100. A NDUFA9 antibody (Mitosciences) was used to stain for complex I and visualised using an Alexa Fluor® 488 secondary antibody (Invitrogen).

#### **Complementation assay**

An FIV (feline immunodeficiency virus) based lentiviral system was used to transduce patients and control cell lines with wild type and mutant NDUFA9, as described previously.<sup>7</sup> <sup>10</sup> The activities of complex I and citrate synthase were measured spectrophotometrically as described by Sgobbo *et al.*<sup>17</sup>

#### RESULTS

#### Homozygosity mapping

In the patient, 32 regions with at least 400 consecutive, homozygous SNPs were present on 14 different chromosomes ranging from 3.8 Mb to 21.1 Mb with a total of 255.8 Mb. Genes with a possible mitochondrial function were identified using continuously updated information from the MitoP2 database,<sup>18</sup> <sup>19</sup> the MitoCarta compendium<sup>20</sup> <sup>21</sup> and our own literature based information. Of the 136 candidate genes identified in the homozygosity regions, two genes were known to be related to complex I: *NDUFB2* (NADH dehydrogenase (ubiquinone) 1  $\beta$  subcomplex, 2, 8 kDa), and *NDUFA9* (NADH dehydrogenase (ubiquinone) 1  $\alpha$  subcomplex, 9, 39 kDa).

#### Mutation analysis revealed a p.R321P mutation in NDUFA9

In the patient a homozygous c.962G>C substitution was identified in NDUFA9 leading to an amino acid change from arginine to proline (p.R321P). Both parents were heterozygous for the substitution. The amino acid at position 321 is highly conserved from human to *Drosophila melanogaster* (figure 2). The substitution was predicted to be damaging to protein function by the programs SIFT<sup>22</sup> and PolyPhen,<sup>23</sup> based on evolutionary conservation. Analysis with SOPM,<sup>24</sup> PREDATOR<sup>25</sup> and PSIPRED,<sup>26</sup> which use sequence information and similarities to predict secondary protein structures, showed that the secondary structure changed due to loss of an  $\alpha$  helix in the mutant protein. The *NDUFB2* gene was not sequenced anymore after the pathogenic NDUAF9 mutation was identified.

## Wild type NDUFA9 restores complex I deficiency in patient fibroblasts

Complex I measurements in fibroblasts of patients, transduced with lentiviral clones containing wild-type or mutant NDUFA9 showed that only wild type NDUFA9 was able to restore the

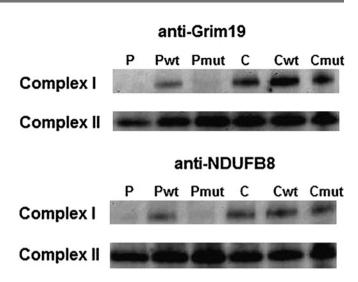

**Figure 3** Total amount of mature complex I is restored in fibroblasts of the patient transduced with WT NDUFA9. BN-PAGE followed by western blotting using the anti-GRIM19 and the anti-NDUFB8 antibody shows a decrease in the amount of complex I compared to complex II in patient versus control fibroblasts. Complementation of patient fibroblasts with wild-type NDUFA9 (Pwt), but not with mutant NDUFA9 (Pmut) restores the amount of complex I. Cwt: complementation of control with wild-type NDUFA9; Cmut: complementation of control with mutant NDUFA9.

complex I activity in the patient fibroblasts, confirming that the p.R321P mutation causes the complex I deficiency and related disease (table 1).

To investigate if the reduced complex I activity in patient fibroblasts was due to a decrease in the total amount of complex I, Blue Native PAGE was performed on mitoplasts. Results using

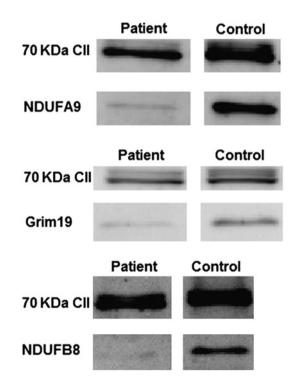

**Figure 4** Western blot analysis on total protein extract from fibroblasts shows instability of the NDUFA9 protein. Results show a decreased amount of NDUFA9, GRIM19, and NDUFB8 protein in the patient using anti-70 KDa complex II subunit as a control.

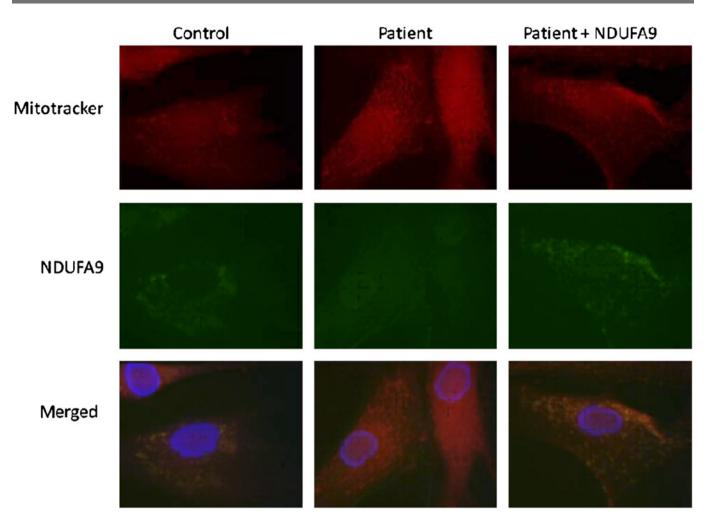

Figure 5 Immunofluorescence staining shows absence of complex I (NDUFA9) in fibroblasts of the patient. Red fluorescence represents mitochondria, green fluorescence complex I, and blue fluorescence the nucleus. In the patient, complex I is absent as shown in the middle row and in the merged pictures. Complementation with wild-type NDUFA9 in patient fibroblasts clearly restores the amount of complex I protein.

antibodies against GRIM19 and NDUFB8 demonstrated a strong decrease in the amount of mature complex I, which was only barely visible (figure 3). Transduction with wild type NDUFA9 resulted in an increased amount of complex I, which is compatible with the restored complex I activity (table 1). A western blot was performed on total protein extract from fibroblasts to check whether the mutation affected protein stability. A decrease in total amount of NDUFA9 protein was observed in the patient (figure 4), which could be restored by transduction with wild type NDUFA9 (data not shown). Also, a decreased amount of GRIM19 and NDUFB8 protein was observed (figure 4). Immunofluorescence staining using anti-NDUFA9 only showed a signal in wild-type NDUFA9 (figure 5).

#### DISCUSSION

Our data show that NFUFA9 defects are a new cause of Leigh syndrome. We report the first mutation in NDUFA9 identified in a child with Leigh syndrome and complex I deficiency from consanguineous parents, changing a highly conserved arginine at position 321 by proline. Complex I activity was restored in fibroblasts of the patient by lentiviral transduction with wildtype but not with mutant NDUFA9. These data confirm that the NDUFA9 mutation causes the complex I deficiency and related disease. Defects in the mtDNA as well as in nuclear genes have been described in patients with complex I deficiency and Leigh syndrome.<sup>8</sup> Mutations have been identified in several essential complex I genes in Leigh syndrome, like NDUFV1,<sup>27</sup> NDUFS1,<sup>28</sup> NDUFS3,<sup>29</sup> NDUFS4,<sup>30</sup> NDUFS7,<sup>31</sup> NDUFS8,<sup>32</sup> NDUFA1,<sup>33</sup> NDUFA2,<sup>34</sup> NDUFA10,<sup>35</sup> NDUFAF2,<sup>36</sup> c8orf38,<sup>21</sup> c20orf7,<sup>8</sup> and FOXRED1.<sup>11</sup> Most of these genes encode for subunits belonging to the core subunits of complex I, while others are accessory subunits or assembly factors. The exact role of FOXRED1 in complex I is still unclear.

NDUFA9 is one of the nuclear encoded structural accessory subunits located in the peripheral part of complex I. Previous findings have shown that absence of the NDUFS8 subunit, which is thought to connect the membrane and peripheral domains of complex I,<sup>37</sup> led to dramatically reduced levels of NDUFA9.<sup>38</sup> This suggested that NDUFA9 serves as an anchor connecting the peripheral arm with the membrane arm.<sup>37–39</sup> We hypothesise that the structurally altered NDUFA9 in the patient is not properly incorporated, resulting in loss of this connection. This may lead to the instability and fast degradation of the complex I. Seven of the 45 complex I subunits are mtDNA encoded while the remaining 38 are nDNA encoded.<sup>40</sup> The latter group consists of seven core subunits and 31 accessory subunits. For the core subunits, primary roles in electron transfer

and proton translocation have been demonstrated, while the exact role of the accessory subunits is less well understood. A function in the stabilisation or biogenesis of the enzyme complex has been proposed, but also regulation of activity or the assembly of other subunits into the holocomplex as well as a role in preventing ROS generation and protection against oxidative damage.<sup>35 41 42</sup> Our data indicate an important role for NDUFA9 in proper complex I function, probably due to its role in maintaining stability.

In our cohort, no patients with a similar phenotype with complex I deficiency and Leigh syndrome were present. However, we have additionally screened the NDUFA9 gene in 34 patients with complex I deficiency (ranging from 13-70% complex I activity of the controls), in whom no mutations were present in the mtDNA. None of these patients was diagnosed with Leigh syndrome. In other patients with Leigh syndrome available for screening, Leigh syndrome was associated with a deficiency of other mitochondrial respiratory chain complexes. No additional pathogenic NDUFA9 mutations were identified, confirming the emerging picture that nuclear gene defects in mitochondrial diseases are limited to only a few patients and families and demonstrating that Leigh syndrome is a genetically heterogeneous neurodegenerative disorder. This NDUFA9 defect causes a severe Leigh phenotype expressed by the early death of the child, and the combination of diffuse affection of all brain structures as seen with cerebral MRI and the striatal necrosis.

Massive parallel sequencing of candidate genes or all genes (exome) is increasingly and successfully applied to identify the underlying gene defect in patients with mitochondrial disease.<sup>12</sup> <sup>13</sup> Recent advances in sequencing technologies show that combining whole exome sequencing with homozygosity mapping is a successful approach to identify disease loci in patients.<sup>43 44</sup> It can be expected that with the increase in speed and drop in costs of these approaches this method will become the method of choice, especially when the number of candidate genes is large and the selection criteria limited. As these new approaches will yield increasing numbers of potentially damaging variants, it will be essential to incorporate functional tests to distinguish the disease-causing mutations from other variants. Our study shows that homozygosity mapping and candidate gene analysis can still be a successful alternative in selected patients and that in our hands the lentiviral transduction system is a rapid and effective way for performing complementation assays in OXPHOS disease.

**Acknowledgements** We are grateful to Dr M Vermeulen (paediatrician at the Department of Pediatrics, Erasmus MC, Rotterdam) for referring the patient to us, and Dr G Mancini for genetic counselling of the family. SNP-array analysis was performed by the section Cytogenetics of the Department of Human Genetics (Nijmegen, The Netherlands). We would like to thank Dr G Nicolaes for performing the prediction analysis using PREDATOR and PSIPRED.

Funding This work was supported by an EU grant to the MitoCircle project (Sixth Framework Program, contr. no. 005260) and by the Alma in Silico project (EMR. INT4.-1.3.-2008-03/003). HP was supported by the Impulse & Networking Fund of the Helmholtz Association in the framework of the Helmholtz Alliance for Mental Health in an Ageing Society (HA-215), the German Network for Mitochondrial Disorders (mitoNET 01GM0862 and 01GM0867), and Systems Biology of Metabotypes (SysMBo 0315494A).

#### Competing interests None.

#### Patient consent Obtained.

Ethics approval This study was performed within the diagnostic patient care at the Department of Clinical Genetics.

**Contributors** BB analysed and evaluated all data, wrote the paper, and is guarantor. MG performed the experiments, analysed the data, wrote the paper, and is also

guarantor. WS was involved in the Blue Native experiments. AS was involved in the data analysis. EJ performed part of the mutation analysis. DH performed part of the data analysis. RO was involved in the patient care. EL performed part of the mutation analysis. HP and KD were involved in the complementation assays. GS performed the OXPHOS measurements. IdeC was involved in the patient care and provided all clinical findings and patient samples. HS was involved in writing the paper and is also guarantor. All authors have critically revised the paper.

Provenance and peer review Not commissioned; externally peer reviewed.

#### REFERENCES

- Skladal D, Halliday J, Thorburn DR. Minimum birth prevalence of mitochondrial respiratory chain disorders in children. *Brain* 2003;126:1905–12.
- Taylor RW, Turnbull DM. Mitochondrial DNA mutations in human disease. Nat Rev Genet 2005;6:389–402.
- Wallace DC. Mitochondrial DNA mutations in disease and aging. *Environ Mol Mutagen* 2010;51:440–50.
- Chinnery PF, Zeviani M. 155th ENMC workshop: polymerase gamma and disorders of mitochondrial DNA synthesis, 21-23 September 2007, Naarden, The Netherlands. *Neuromuscul Disord* 2008;18:259–67.
- Haas RH, Parikh S, Falk MJ, Saneto RP, Wolf NI, Darin N, Wong LJ, Cohen BH, Naviaux RK. The in-depth evaluation of suspected mitochondrial disease. *Mol Genet Metab* 2008;94:16–37.
- Kirby DM, Thorburn DR. Approaches to finding the molecular basis of mitochondrial oxidative phosphorylation disorders. *Twin Res Hum Genet* 2008;**11**:395–411.
  Danhauser K, Iuso A, Haack TB, Freisinger P, Brockmann K, Mayr JA, Meitinger T,
- Danhauser K, Iuso A, Haack TB, Freisinger P, Brockmann K, Mayr JA, Meitinger T, Prokisch H. Cellular rescue-assay aids verification of causative DNA-variants in mitochondrial complex I deficiency. *Mol Genet Metab* 2011;103:161–6.
- Gerards M, Sluiter W, van den Bosch BJ, de Wit LE, Calis CM, Frentzen M, Akbari H, Schoonderwoerd K, Scholte HR, Jongbloed RJ, Hendrickx AT, de Coo IF, Smeets HJ. Defective complex I assembly due to C20orf7 mutations as a new cause of Leigh syndrome. J Med Genet 2010;47:507–12.
- Gerards M, van den Bosch B, Calis C, Schoonderwoerd K, van Engelen K, Tijssen M, de Coo R, van der Kooi A, Smeets H. Nonsense mutations in CABC1/ADCK3 cause progressive cerebellar ataxia and atrophy. *Mitochondrion* 2010;10:510–15.
- Gerards M, van den Bosch BJ, Danhauser K, Serre V, van Weeghel M, Wanders RJ, Nicolaes GA, Sluiter W, Schoonderwoerd K, Scholte HR, Prokisch H, Rotig A, de Coo IF, Smeets HJ. Riboflavin-responsive oxidative phosphorylation complex I deficiency caused by defective ACAD9: new function for an old gene. *Brain* 2011;134:210–19.
- Calvo SE, Tucker EJ, Compton AG, Kirby DM, Crawford G, Burtt NP, Rivas M, Guiducci C, Bruno DL, Goldberger OA, Redman MC, Wiltshire E, Wilson CJ, Altshuler D, Gabriel SB, Daly MJ, Thorburn DR, Mootha VK. High-throughput, pooled sequencing identifies mutations in NUBPL and FOXRED1 in human complex I deficiency. Nat Genet 2010;42:851–8.
- Vasta V, Ng SB, Turner EH, Shendure J, Hahn SH. Next generation sequence analysis for mitochondrial disorders. *Genome Med* 2009;1:100.
- Haack TB, Danhauser K, Haberberger B, Hoser J, Strecker V, Boehm D, Uziel G, Lamantea E, Invernizzi F, Poulton J, Rolinski B, Iuso A, Biskup S, Schmidt T, Mewes HW, Wittig I, Meitinger T, Zeviani M, Prokisch H. Exome sequencing identifies ACAD9 mutations as a cause of complex I deficiency. *Nat Genet* 2010;42:1131–4.
- van Eijsden RG, Gerards M, Eijssen LM, Hendrickx AT, Jongbloed RJ, Wokke JH, Hintzen RQ, Rubio-Gozalbo ME, De Coo IF, Briem E, Tiranti V, Smeets HJ. Chip-based mtDNA mutation screening enables fast and reliable genetic diagnosis of OXPHOS patients. *Genet Med* 2006;8:620–7.
- Seelow D, Schuelke M, Hildebrandt F, Numberg P. HomozygosityMapper—an interactive approach to homozygosity mapping. *Nucleic Acids Res* 2009;37:W593—9.
- Nijtmans LG, Henderson NS, Holt JJ. Blue Native electrophoresis to study mitochondrial and other protein complexes. *Methods* 2002;26:327–34.
- Sgobbo P, Pacelli C, Grattagliano I, Villani G, Cocco T. Carvedilol inhibits mitochondrial complex I and induces resistance to H202 -mediated oxidative insult in H9C2 myocardial cells. *Biochim Biophys Acta* 2007;**1767**:222–32.
- Elstner M, Andreoli C, Klopstock T, Meitinger T, Prokisch H. The mitochondrial proteome database: MitoP2. *Methods Enzymol* 2009;457:3–20.
- Prokisch H, Ahting U. MitoP2, an integrated database for mitochondrial proteins. Methods Mol Biol 2007;372:573-86.
- Calvo S, Jain M, Xie X, Sheth SA, Chang B, Goldberger OA, Spinazzola A, Zeviani M, Carr SA, Mootha VK. Systematic identification of human mitochondrial disease genes through integrative genomics. *Nat Genet* 2006;38:576–82.
- Pagliarini DJ, Calvo SE, Chang B, Sheth SA, Vafai SB, Ong SE, Walford GA, Sugiana C, Boneh A, Chen WK, Hill DE, Vidal M, Evans JG, Thorburn DR, Carr SA, Mootha VK. A mitochondrial protein compendium elucidates complex I disease biology. *Cell* 2008;134:112–23.
- Ng PC, Henikoff S. Accounting for human polymorphisms predicted to affect protein function. *Genome Res* 2002;12:436–46.
- Adzhubei IA, Schmidt S, Peshkin L, Ramensky VE, Gerasimova A, Bork P, Kondrashov AS, Sunyaev SR. A method and server for predicting damaging missense mutations. *Nat Methods* 2010;7:248–9.
- 24. **Geourjon C,** Deleage G. SOPM: a self-optimized method for protein secondary structure prediction. *Protein Eng* 1994;**7**:157-64.
- Frishman D, Argos P. Seventy-five percent accuracy in protein secondary structure prediction. *Proteins* 1997;27:329–35.

- McGuffin LJ, Bryson K, Jones DT. The PSIPRED protein structure prediction server. Bioinformatics 2000;16:404-5.
- Schuelke M, Smeitink J, Mariman E, Loeffen J, Plecko B, Trijbels F, Stockler-Ipsiroglu S, van den Heuvel L. Mutant NDUFV1 subunit of mitochondrial complex I causes leukodystrophy and myoclonic epilepsy. *Nat Genet* 1999;21:260–1.
- Martin MA, Blazquez A, Gutierrez-Solana LG, Fernandez-Moreira D, Briones P, Andreu AL, Garesse R, Campos Y, Arenas J. Leigh syndrome associated with mitochondrial complex I deficiency due to a novel mutation in the NDUFS1 gene. *Arch Neurol* 2005;62:659–61.
- Benit P, Slama A, Cartault F, Giurgea I, Chretien D, Lebon S, Marsac C, Munnich A, Rotig A, Rustin P. Mutant NDUFS3 subunit of mitochondrial complex I causes Leigh syndrome. J Med Genet 2004;41:14–17.
- Petruzzella V, Vergari R, Puzziferri I, Boffoli D, Lamantea E, Zeviani M, Papa S. A nonsense mutation in the NDUFS4 gene encoding the 18 kDa (AQDQ) subunit of complex I abolishes assembly and activity of the complex in a patient with Leigh-like syndrome. *Hum Mol Genet* 2001;10:529–35.
- Smeitink J, van den Heuvel L. Human mitochondrial complex I in health and disease. Am J Hum Genet 1999;64:1505–10.
- Loeffen J, Smeitink J, Triepels R, Smeets R, Schuelke M, Sengers R, Trijbels F, Hamel B, Mullaart R, van den Heuvel L. The first nuclear-encoded complex I mutation in a patient with Leigh syndrome. *Am J Hum Genet* 1998;63:1598–608.
- Fernandez-Moreira D, Ugalde C, Smeets R, Rodenburg RJ, Lopez-Laso E, Ruiz-Falco ML, Briones P, Martin MA, Smeitink JA, Arenas J. X-linked NDUFA1 gene mutations associated with mitochondrial encephalomyopathy. *Ann Neurol* 2007:61:73–83.
- Hoefs SJ, Dieteren CE, Distelmaier F, Janssen RJ, Epplen A, Swarts HG, Forkink M, Rodenburg RJ, Nijtmans LG, Willems PH, Smeitink JA, van den Heuvel LP. NDUFA2 complex I mutation leads to Leigh disease. *Am J Hum Genet* 2008:82:1306–15.
- Hoefs SJ, van Spronsen FJ, Lenssen EW, Nijtmans LG, Rodenburg RJ, Smeitink JA, van den Heuvel LP. NDUFA10 mutations cause complex I deficiency in a patient with Leigh disease. *Eur J Hum Genet* 2011;19:270–4.

- Herzer M, Koch J, Prokisch H, Rodenburg R, Rauscher C, Radauer W, Forstner R, Pilz P, Rolinski B, Freisinger P, Mayr JA, Sperl W. Leigh disease with brainstem involvement in complex I deficiency due to assembly factor NDUFAF2 defect. *Neuropediatrics* 2010;41:30–4.
- Chevallet M, Dupuis A, Lunardi J, van Belzen R, Albracht SP, Issartel JP. The Nuol subunit of the Rhodobacter capsulatus respiratory Complex I (equivalent to the bovine TYKY subunit) is required for proper assembly of the membraneous and peripheral domains of the enzyme. *Eur J Biochem* 1997;**250**:451–8.
- Procaccio V, Wallace DC. Late-onset Leigh syndrome in a patient with mitochondrial complex I NDUFS8 mutations. *Neurology* 2004;62:1899–901
- Ugalde C, Vogel R, Huijbens R, Van Den Heuvel B, Smeitink J, Nijtmans L. Human mitochondrial complex I assembles through the combination of evolutionary conserved modules: a framework to interpret complex I deficiencies. *Hum Mol Genet* 2004;13:2461–72.
- Hirst J, Carroll J, Fearnley IM, Shannon RJ, Walker JE. The nuclear encoded subunits of complex I from bovine heart mitochondria. *Biochim Biophys Acta* 2003;1604:135–50.
- Janssen RJ, Nijtmans LG, van den Heuvel LP, Smeitink JA. Mitochondrial complex I: structure, function and pathology. J Inherit Metab Dis 2006;29:499–515.
- Koene S, Willems PH, Roestenberg P, Koopman WJ, Smeitink JA. Mouse models for nuclear DNA-encoded mitochondrial complex I deficiency. *J Inherit Metab Dis* 2011;34:293–307.
- 43. Bilguvar K, Ozturk AK, Louvi A, Kwan KY, Choi M, Tatli B, Yalnizoglu D, Tuysuz B, Caglayan AO, Gokben S, Kaymakcalan H, Barak T, Bakircioglu M, Yasuno K, Ho W, Sanders S, Zhu Y, Yilmaz S, Dincer A, Johnson MH, Bronen RA, Kocer N, Per H, Mane S, Pamir MN, Yalcinkaya C, Kumandas S, Topcu M, Ozmen M, Sestan N, Lifton RP, State MW, Gunel M. Whole-exome sequencing identifies recessive WDR62 mutations in severe brain malformations. *Nature* 2010;467:207–10.
- Choi M, Scholl UI, Ji W, Liu T, Tikhonova IR, Zumbo P, Nayir A, Bakkaloglu A, Ozen S, Sanjad S, Nelson-Williams C, Farhi A, Mane S, Lifton RP. Genetic diagnosis by whole exome capture and massively parallel DNA sequencing. *Proc Natl Acad Sci U* S A 2009;106:19096–101.

#### Journal of Medical Genetics alerts

Sign up for our electronic table of contents alerts and you will never miss new issues of *Journal* of *Medical Genetics* when published online. Stay ahead and up to date by visiting **jmg.bmj.com**.



## Defective NDUFA9 as a novel cause of neonatally fatal complex I disease

B J C van den Bosch, M Gerards, W Sluiter, A P A Stegmann, E L C Jongen, D M E I Hellebrekers, R Oegema, E H Lambrichs, H Prokisch, K Danhauser, K Schoonderwoerd, I F M de Coo and H J M Smeets

*J Med Genet* 2012 49: 10-15 originally published online November 23, 2011 doi: 10.1136/jmedgenet-2011-100466

Updated information and services can be found at: http://jmg.bmj.com/content/49/1/10

These	inal	luda.
mese	IIICI	uue.

Supplementary Material	Supplementary material can be found at: http://jmg.bmj.com/content/suppl/2011/11/22/jmedgenet-2011-100466 .DC1.html
References	This article cites 44 articles, 12 of which you can access for free at: http://jmg.bmj.com/content/49/1/10#BIBL
Email alerting service	Receive free email alerts when new articles cite this article. Sign up in the box at the top right corner of the online article.
<b>.</b>	Articles on similar tanks can be found in the following collections

Ιορις	Articles on similar topics can be found in the following collections
Collections	Editor's choice (113) Epidemiology (625) Metabolic disorders (324) Molecular genetics (1243) Muscle disease (144) Neuromuscular disease (253)

Notes

To request permissions go to: http://group.bmj.com/group/rights-licensing/permissions

To order reprints go to: http://journals.bmj.com/cgi/reprintform

To subscribe to BMJ go to: http://group.bmj.com/subscribe/